NAGUNOORI SAMPATH 11/11/2022 16:54:43

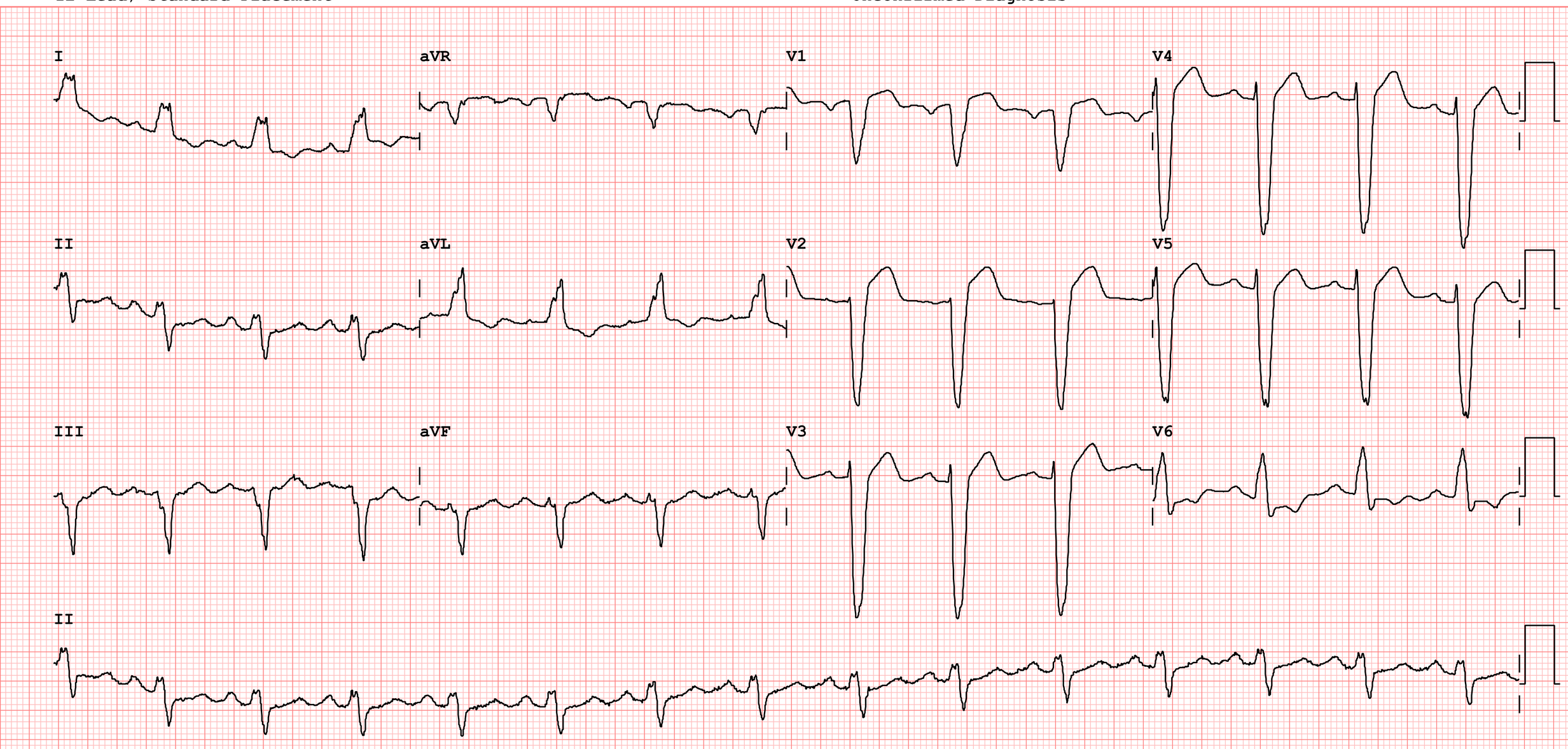
53 Years Male SRINIVASA HEART CENTRE,HNK,WGL.

Rate	88	. SINUS RHYTHM	normal P axis, V-rate 50- 99
RR	682	. BORDERLINE PROLONGED PR INTERVAL	PR >202, V-rate 50- 90
PR	204	. LEFT ATRIAL ENLARGEMENT	P, P'>60mS, <-0.15mV V1
QRSD	150	. LEFT BUNDLE BRANCH BLOCK	QRSd>120, broad/notched R
QT	395	. BASELINE WANDER IN LEAD(S) I,II,aVR,aVL,aVF,V2,V3,V4,V5	
QTcB	478		
QTcF	449		
--AXIS--			
P	56		
QRS	-35		
T	118		

- ABNORMAL ECG -

12 Lead; Standard Placement

Unconfirmed Diagnosis



Device: Speed: 25 mm/sec Limb: 10 mm/mV Chest: 10.0 mm/mV F 60~ 0.15-150 Hz 100B CL P?